## THE CARACTERISTICS OF THE RADIOLOGICAL STUDIES

## REQUIRED FOR THE DIAGNOSIS OF

**OSTEOCHONDROSIS (OCD)** 

IN THE PRE-HORSE



Manuel Novales DVM, PhD
The Head of the Diagnostic Center
pv1nodum@uco.es

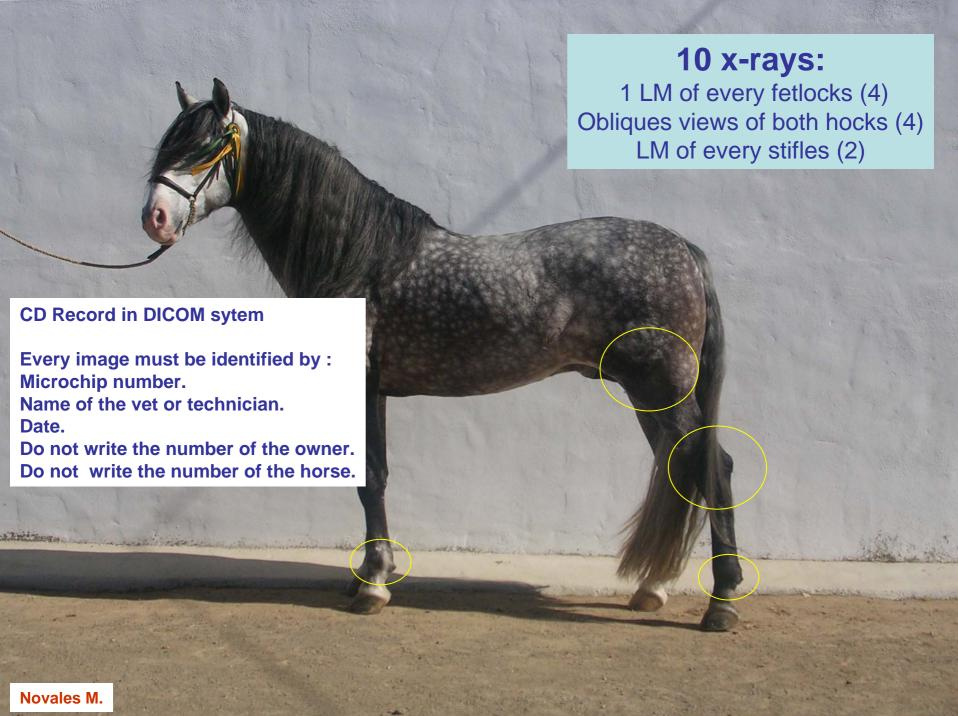

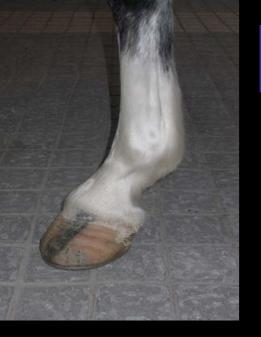

## FETLOCK METACARPOPHALANGEAL/METARSOPHALANGEAL JOINT

1 Lateromedial view of EACH fetlock: forelimb and hindlimb

O.K.

We only want to see the sagittal ridge of third metacarpal bone (in the dorsal portion)

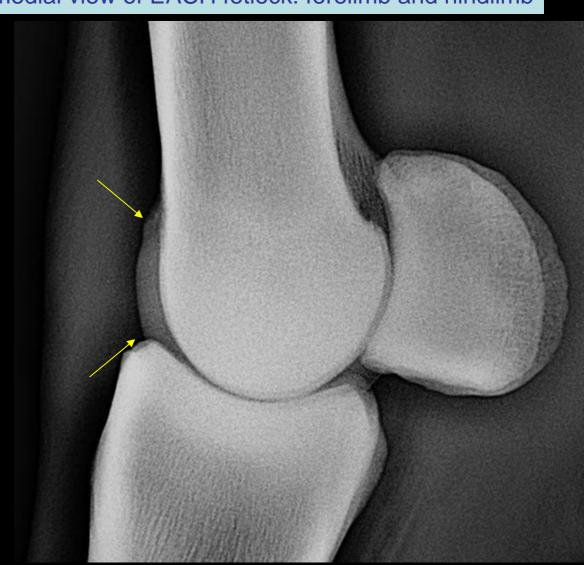

## Not allowed. Impossible to value the sagittal ridge

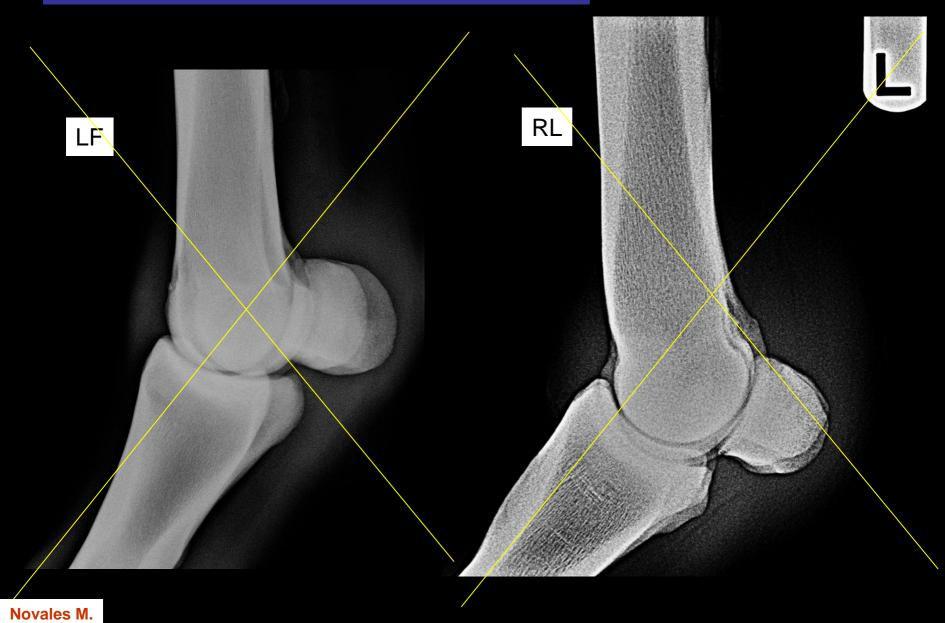

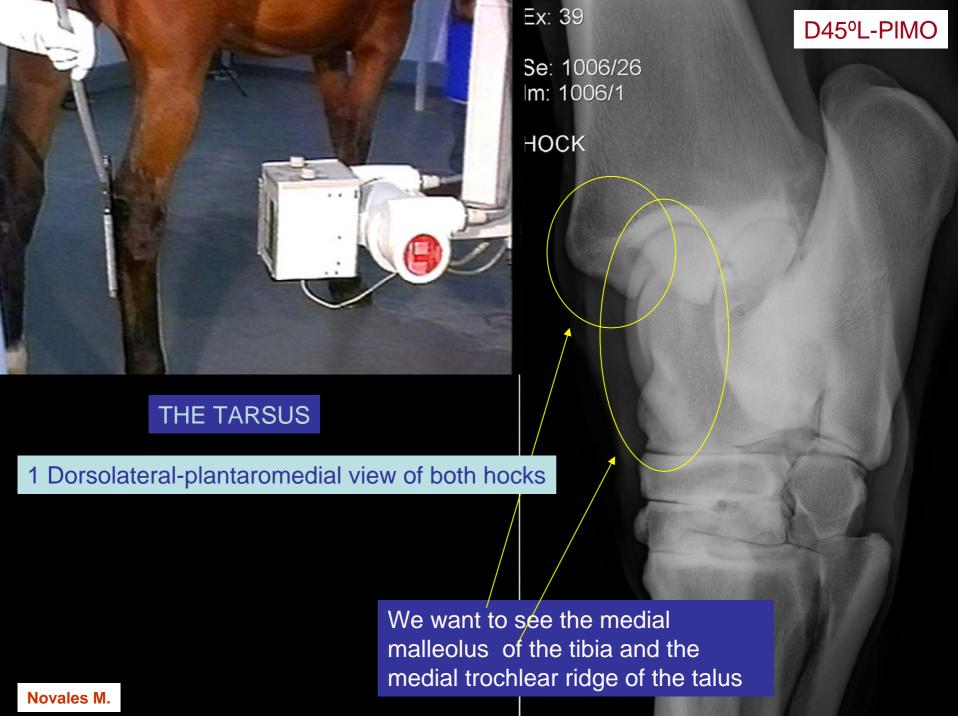

We want to see the distal intermediate ridge of the tibia and the lateral trochlear ridge of the talus.



THE TARSUS





1 Dorsomedial-plantarolateral *or* Plantarolateral-dorsomedial of both hocks

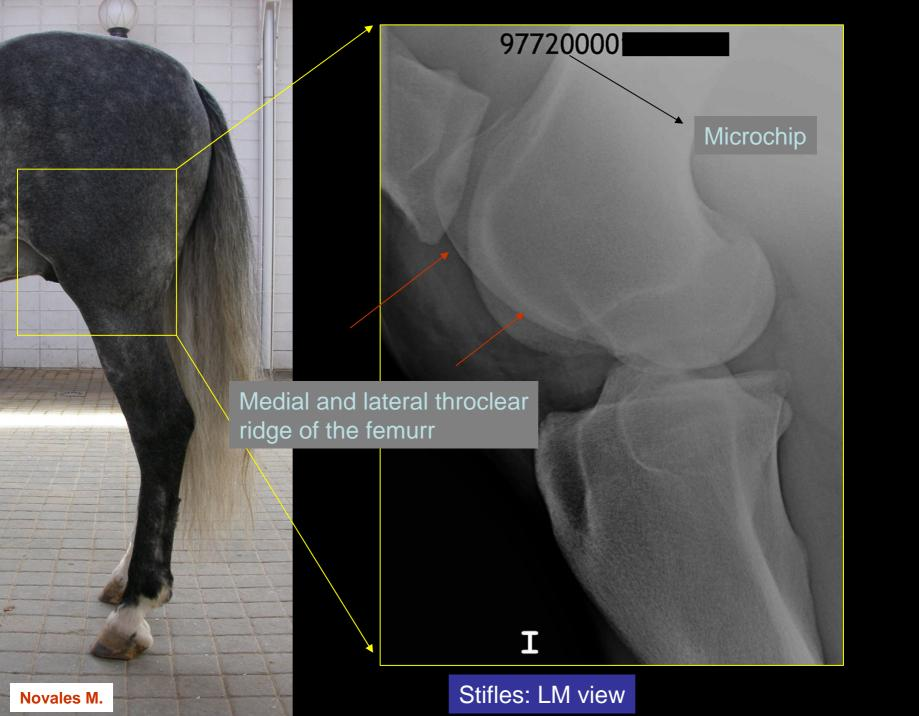

Not allowed. Impossible to value the proximal part of the medial and lateral trochlear ridge of the femur

